## **Dr. Mustafa Qamar**

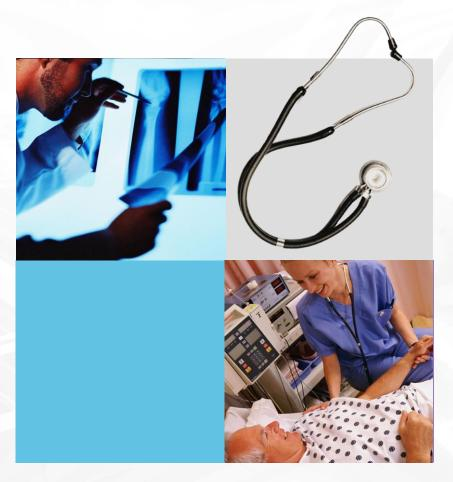

## Approach To Chest Pain

www.revivephysio.net

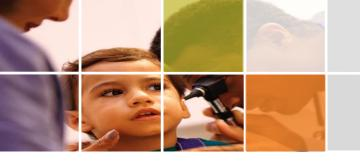

# Approach To Chest Pain

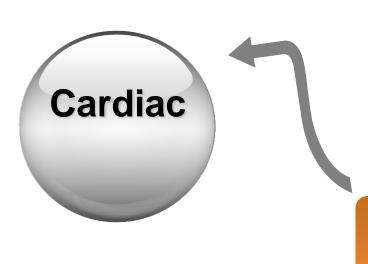

**Approach To Chest Pain** 

Non-Cardiac

#### CHEST, RIB, BREAST PAIN

**CARDIAC NON ISCHEMIC ISCHEMIC ANGINA PERICARDITIS AORTIC DISSECTION** MI **AORTIC ANEURYSM** 

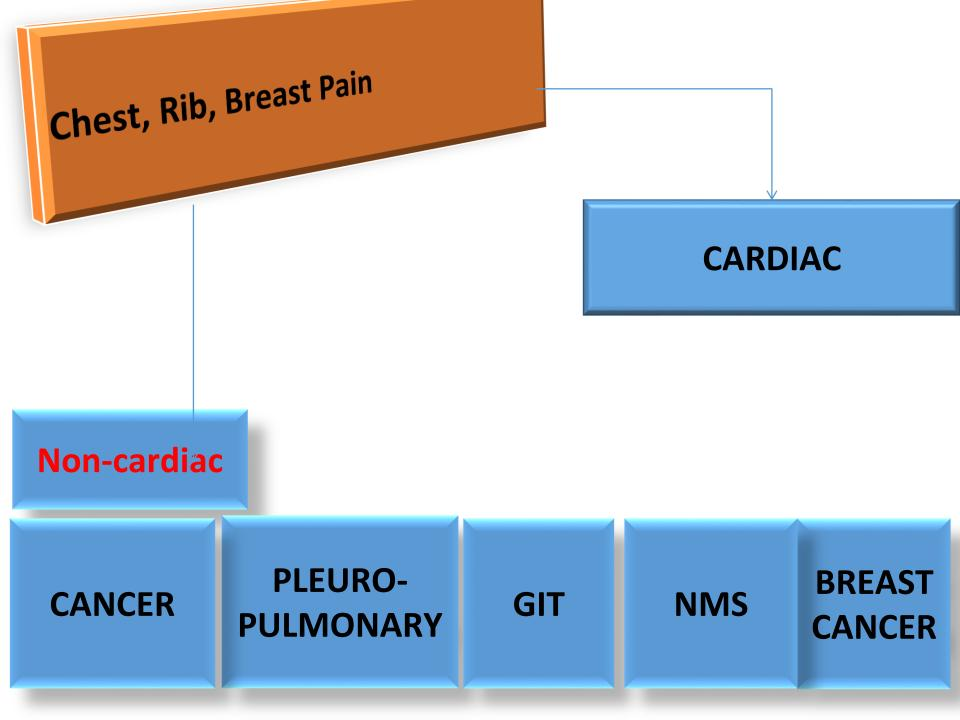

#### Chest, Rib, Breast Pain

**Cardiac** 

**Ischemic** 

**Angina** 

Activity Related, Last 2-5 Minutes, Relieved By NTG

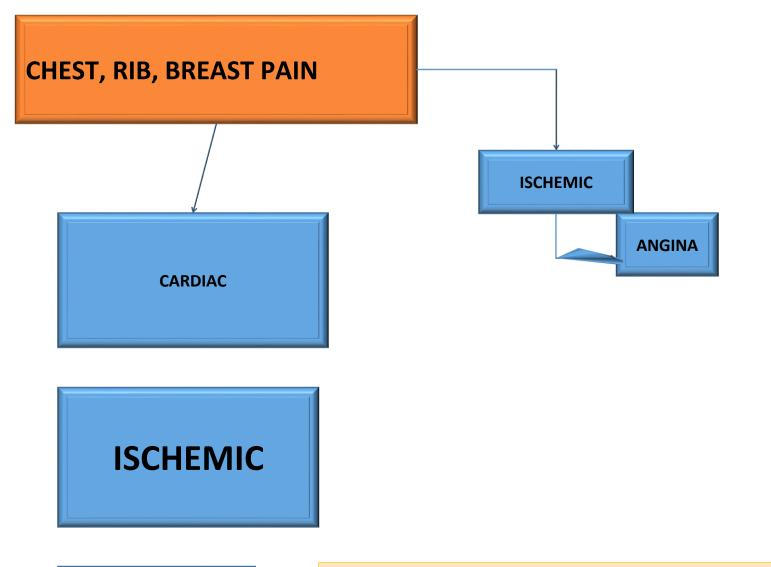

MI

AT REST, LAST>30 MINUTES, NOT RELEIVED BY NTG

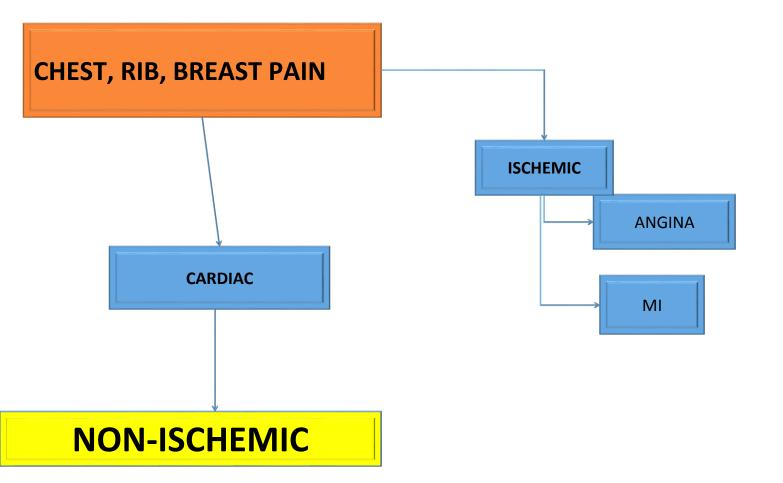

**PERICARDITIS** 

PAIN WORSEN LYING DOWN AND INSPIRATION
PAIN RELEIVED BY SITTING UP

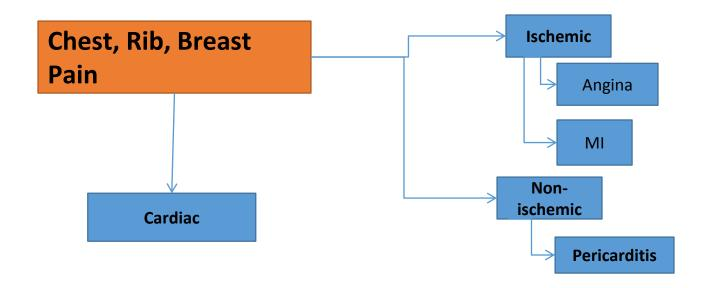

**Non-ischemic** 

Aortic Dissection

**Sudden And Severe At Inception** 

May Be Chest And/or Back Pain

Pulse Deficits Or Aortic Valve Insufficiency

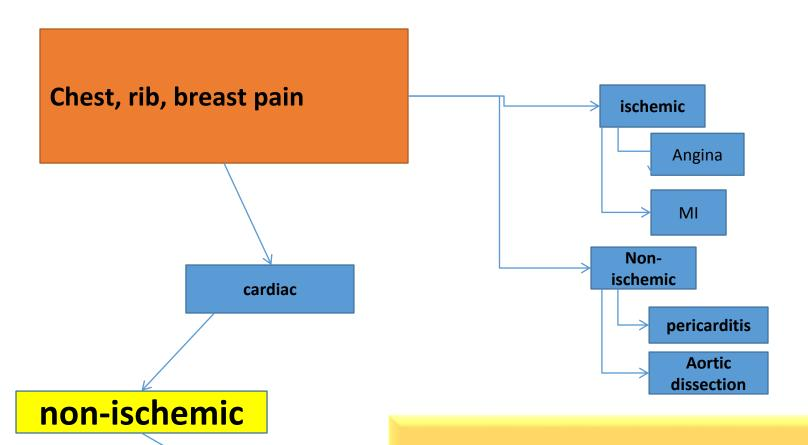

Aortic

Aneurysm

Deep steady pain located at site of pressure on musculoskeletal system

May have cough, dysphagia

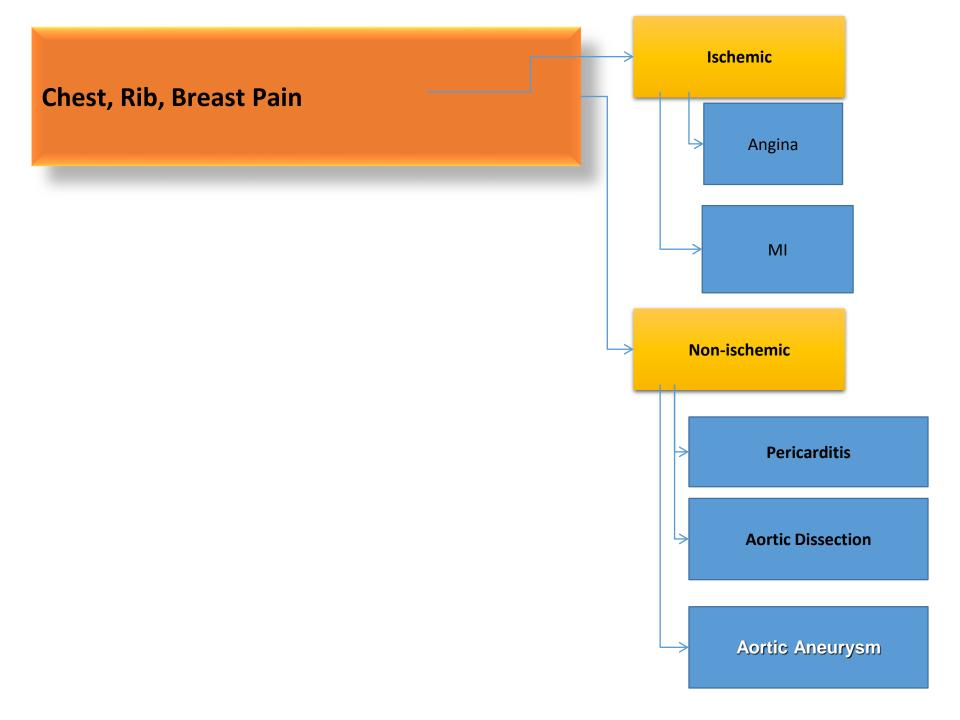

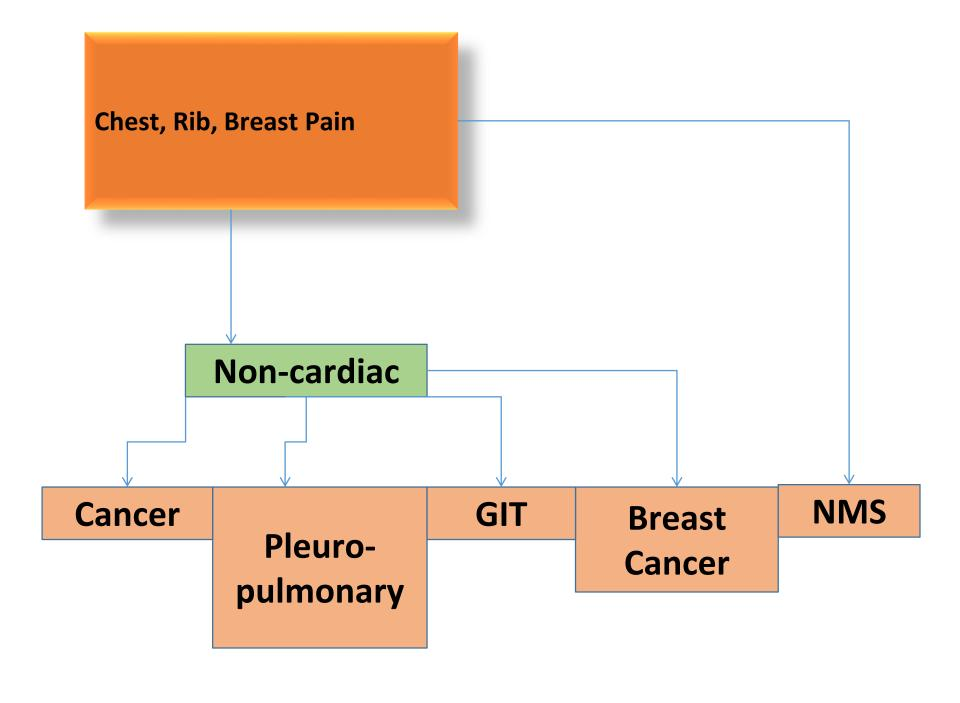

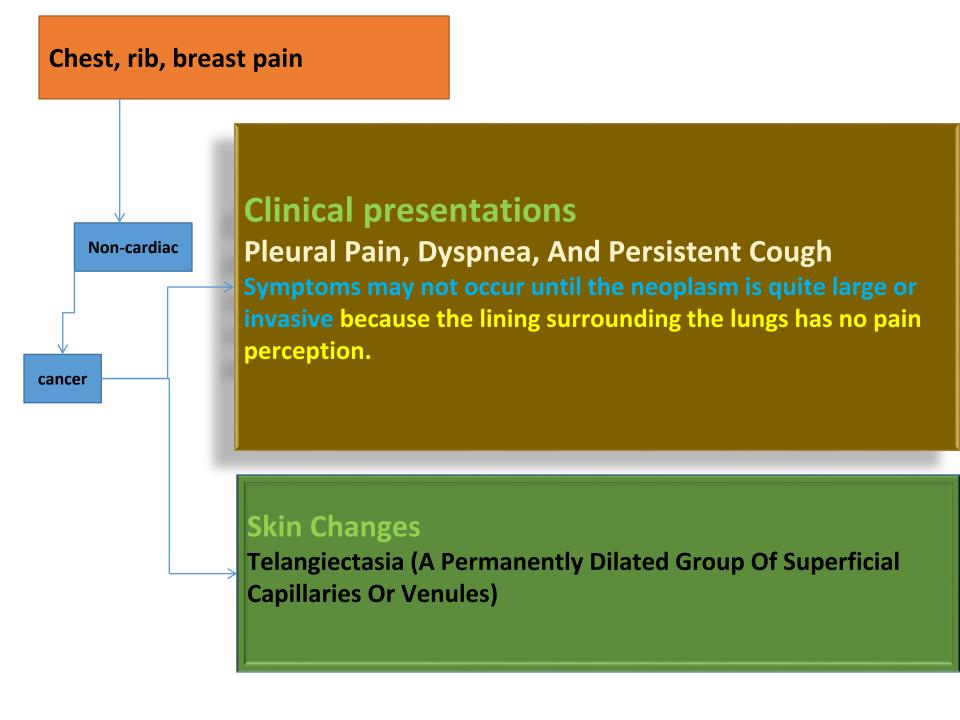

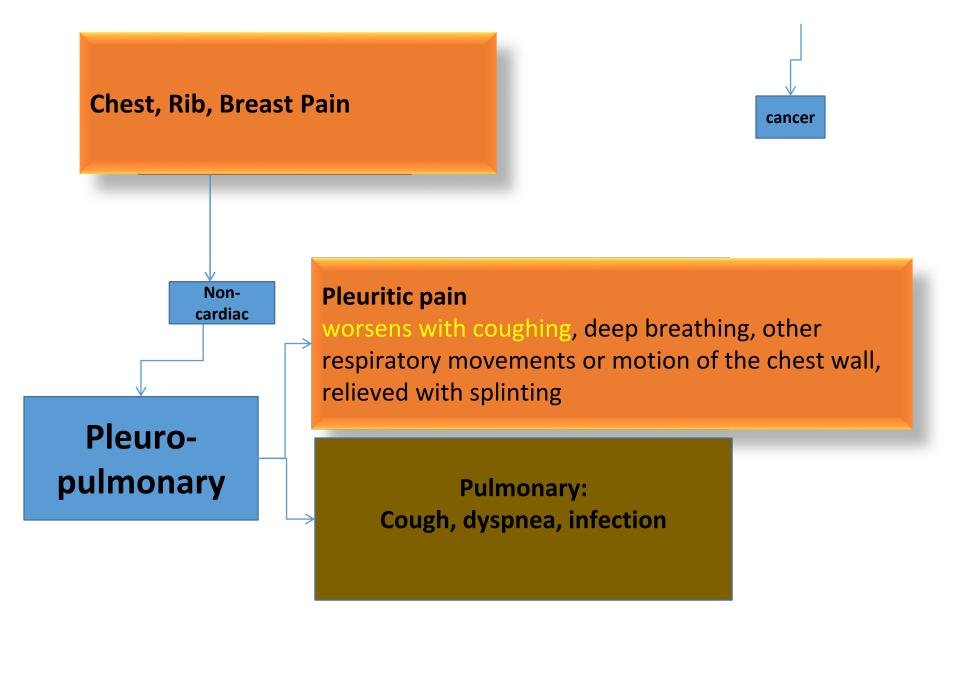

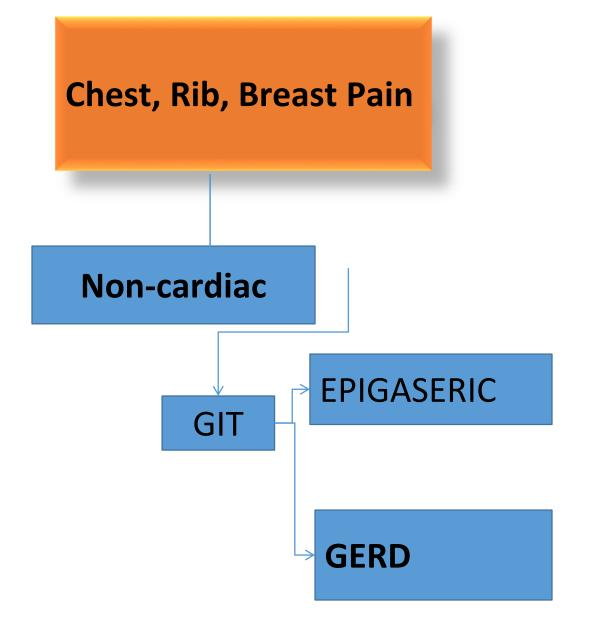

cancer

Pleuropulmonary Chest, rib, breast pain

cancer

**Pleuro-pulmonary** 

**GIT** 

Non-cardiac

**CONDITIONS** 

BREAST PMH

CLINICAL PRESENTATIONS

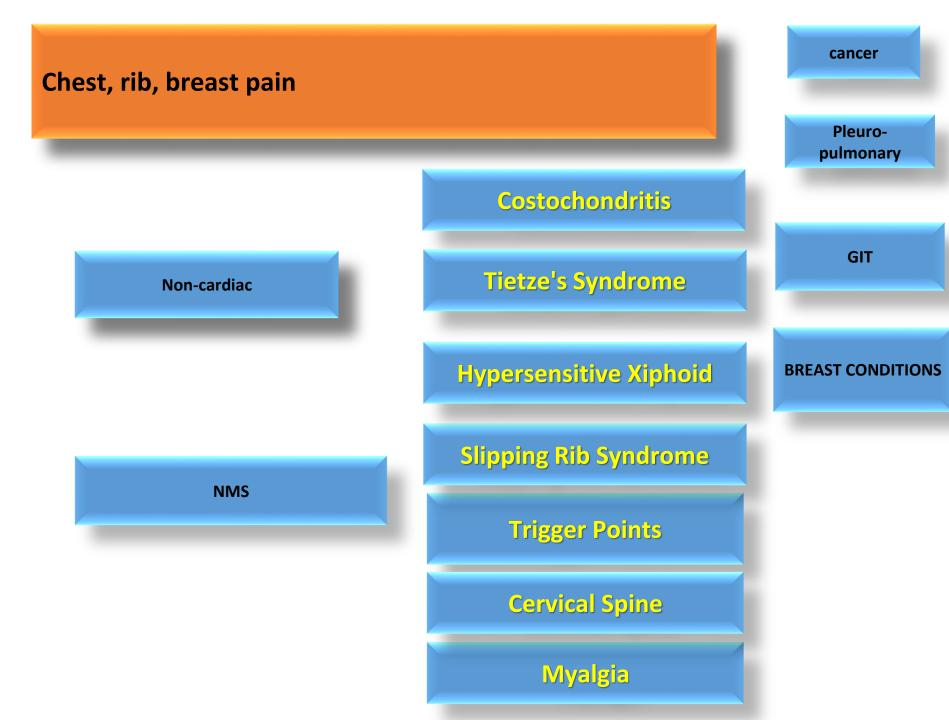

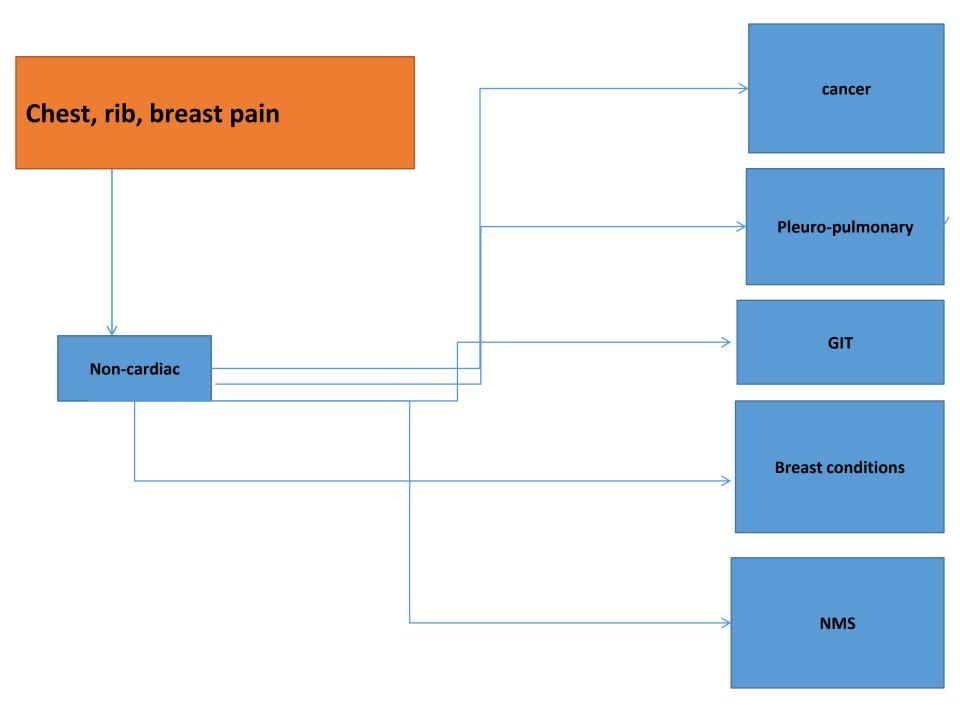

#### Chest, rib, breast pain



- Non tender, firm, or hard lump
- Unusual discharge from nipple
- Skin or nipple rétraction
- Redness or skin rash over the breast or nipple
- Generalized hardness, enlargement, shrinking
- Unusual prominence of veins over the breast
- Enlarged rubbery lymph nodes
- Axillary mass
- Swelling of arm
- Bone or back pain
- Weight loss

### **Dr. Mustafa Qamar**

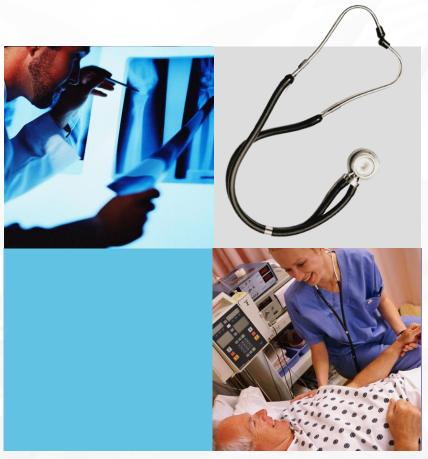

# Thank You!

www.revivephysio.net